

.

 MEDICO RESEARCH CHRONICLES ISSN NO. 2394-3971 DOI NO. 10.26838/MEDRECH.2021.8.5.556



.

Contents available at <u>www.medrech.com</u>

STUDY OF CLINICAL PROFILE AND SURGICAL OUTCOME OF PTERYGIUM IN ADULT PATIENTS AT RURAL TERTIARY CARE HOSPITAL.

Paraali Shah¹, Shubhangi Nigwekar², Aditya Arage³, Rucha Kacha³, Rohit Aphale³

1. Junior Resident, Department of ophthalmology, Rural Medical College, PIMS-DU, Loni, Ahmednagar, Maharashtra, India.

2. Professor, Department of ophthalmology, Rural Medical College, PIMS-DU, Loni, Ahmednagar, Maharashtra, India.

ARTICLE INFO	ABSTRACT	ORIGINAL RESEARCH ARTICLE
Article History Received: August 2021 Accepted: October 2021 Keywords: pterygium, conjunctival autograft with sutures, sutureless conjunctival autograft	Introduction: Pter subconjunctival tiss from McReynaud's membrane graft, ha recurrence, acting a Here we have stud pterygium surgery b (RTCH). Aims/ demographical factor surgical outcome an by various technique hospital-based obse 75 patients, with pterygium surgery their pre-operative, up period of 3 montor with a bimodal peal Most common press presenting with nas grade 2 pterygium astigmatism". Pre-o for 5 patients due patients underwent patients underwent complication was gere areas, which in mo	ygium is a benign, degenerative condition of the sue, for which many surgical techniques ranging operation to conjunctival autograft and amniotic ve been discussed in the literature. Grafts prevent a s a barrier, and have proven to be the gold standard. died the clinical profile and surgical outcome of by various techniques at a Rural tertiary care hospital Objectives: Our primary aim was to study ors and clinical profile of pterygia along with the d postoperative complications of pterygium surgery ues, at RTCH. Materials and Methods : In this, rvational descriptive longitudinal study, we studied primary progressive pterygium, who underwent from September 2019- March 2021 and recorded intraoperative, and postoperative data with a follow- ths. Results: 74.6% of the population were females, a incidence in 31-40 years and 61-70 years (22.6%). sentation in both eyes (46.6%) with 97.3% cases al pterygium. 66.6% of patients presented with a . 50 patients had a pre-operative "with the rule perative keratometry readings could not be assessed to excessive distortion of the corneal surface. 37 graft fixation with no suture no glue while 38 graft fixation with sutures. The most common graft edema which was seen in 53 patients, while
Dr. S. Nigwekar*	standard of treatmer	t for the same.
		2021 www.modroch.com

2021, www.medrech.com

INTRODUCTION

The word pterygium is derived from the Greek word, "pterygoid" meaning 'wing' or 'feather'. It is a benign, degenerative condition of the subconjunctival tissue. ⁽¹⁾

Dry, dusty environment and UV radiation are the proven causes of pterygium and is seen more commonly in the rural area. It is more common on the nasal side but can also present as a double-headed pterygium. Exposure to ultraviolet radiation leading to mutations in the p 53 tumor suppressor gene, facilitates the abnormal proliferation of the limbal epithelium. ⁽²⁾

It presents with irritation, grittiness, and foreign body sensation. Extensive pterygia cause visual disturbances by obscuring the visual axis and by corneal flattening thereby inducing astigmatism⁽²⁾

Other presentations include cosmetic disfigurement, recurrent inflammation, motility restriction, and chances of neoplasia.

There has been a change in the modalities of treatment over the years ranging from medical treatment with beta irradiation and thiotepa drops but the gold standard is surgical excision. Many surgical techniques evolved like- Pterygium excision with the bare sclera, conjunctival autograft (CAG) (sutured or sutureless- with glue or autologous serum), amniotic membrane graft, and use of lamellar keratoplasty (keyhole keratoplasty). ^(3,4)

Here we have studied the clinical profile and surgical outcome of primary progressive pterygium at a Rural Tertiary Care Hospital. (RTCH)

AIMS / OBJECTIVES

To study demographical factors and clinical profile of pterygia, the change in pre and post-pterygium surgery astigmatism, and postoperative complications of Pterygium surgery at RTCH.

MATERIALS AND METHODS

In this, hospital-based observational descriptive longitudinal study, after approval

from the ethics committee and written informed consent from all patients, we studied 75 adult patients, who underwent pterygium surgery from September 2019- March 2021 at RTCH

We studied adult patients above 30 years of age, who underwent surgery for primary progressive pterygium surgery at RTCH and we excluded patients with recurrent pterygium, ocular surface disorders, and patients who underwent 1 step cataract + pterygium surgery.

We studied:

Preoperative variables which included age, gender, occupation, laterality, grade and location of pterygium and preoperative astigmatism (keratometric values obtained with an auto refractometer)

Intraoperative variables included the technique of keratectomy and the method of graft fixation.

Postoperative variables on day 1, 7, 30 and 90 which included graft stability, retraction, edema, graft loss, condition of sutures and post-operative astigmatism.

Surgical Technique: All surgeries were done by trained surgeons. We used local – peribulbar anesthesia with 1% lignocaine with adrenaline. A superior rectus bridle stitch was taken. The neck and body of the pterygium were dissected from the underlying sclera and the pterygium was cut at its neck. Head of the pterygium was avulsed using toothed forceps in **59 cases** (78.67%) and avulsion followed by dissection with 15 number blade in **16 cases** (21.34%) (for removal of pterygial remnants). No cautery was used for the achievement of hemostasis in any case.

Careful dissection was done between the conjunctiva and Tenon's layer to create a superotemporal autograft as thin as possible, in all cases. An effort was made to include limbal stem cells while cutting the limbal edge of the graft. The graft was flipped onto the sclera while maintaining proper orientation of the graft, with the epithelial side up and the limbal edge towards the limbus. The pressure was given over the graft for 2-3 mins with a lens spatula. In cases of smaller grafts, absorbable sutures were taken (vicryl 8-0) for additional stability of the conjunctival graft. The wire speculum was removed carefully without disturbing the graft. A pressure patch bandage was given for the first 24 hours.

Postoperatively, antibiotic eye drops were instilled 4 times a day, cycloplegic drops were instilled twice a day and the eye was patched for 2 days following which antibiotic and steroid combination eye drops were instilled 4 times a day along with tear substitutes 6 times a day.

RESULTS

Total study cases were 75, 74.6% of the total study population were females. Most common age group: 31-40 years and 61-70 vears (22.6%). There were 46.6% of patients with bilateral pterygium. The right eye was affected in 28% of patients. 97.3% of cases presented with nasal pterygium. Grade 2 pterygium was seen in 66.6% of patients. 73.33% of patients had a pre-operative "with astigmatism". **Pre-operative** the rule keratometry readings could not be assessed for 5 patients due to excessive distortion of the corneal surface.

37 patients underwent graft fixation with no suture no glue while 38 patients underwent graft fixation with sutures.

The most common complication was graft edema which was seen in 53 patients (70.66%). Other complications were graft hemorrhage in 10.38% (8 patients), graft retraction in 6.49% cases, corneal Dellen in 2.59% cases, and post-operative granuloma formation in 1 case.

45.45% cases showed a reduction in "with the rule" astigmatism, while 29.87% showed an increase in "with the rule" astigmatism.

DISCUSSION: Pterygium is a degenerative condition, which proliferates as vascularized

granulation tissue invades the cornea, destroying the superficial layers of the stroma and Bowman's membrane while being covered with conjunctival epithelium⁽¹⁾

It tends to affect middle-aged adults, especially in rural areas. It is a cosmetic blemish that also causes visual disturbances and a myriad of other ocular problems, for which surgery is the mainstay of treatment.

preponderance Male has been described by Hashemi H et al ⁽⁶⁾ and many others. However, in this study, 74.6% of patients presenting with a pterygium, were females, which could be due to more ultraviolet exposure in rural areas for their domestic and outdoor work. Similar results were shown by Anthony Vipin das et $al^{(5)}$. These differences in the reported results could be due to behavioral, occupational, and awareness differences between men and women in different areas.

In this study, the most commonly affected age group was 31-40 years (22.6%), as also seen in a study by Angli Manhas et $al^{(8)}$. Also, 22.6% of patients were in the age group of 61-70 years indicating that prolonged cumulative sun exposure with an increase in age may be related to the occurrence of pterygium.

In our study, 46.6% of patients presented with bilateral involvement (suggestive of prolonged UV exposure) followed by unilateral involvement in the right eye in 28% of patients. On the other hand, a study by Das AV et al found unilateral involvement as the most common presentation. ⁽⁵⁾

As described in the literature, we too found that nasal pterygium (97.3%) was more common as there is the sparseness of the subconjunctival tissue in the temporal region and lesser UV radiation exposure, while the nasal region shows pooling of tears along with irritation of tissue.

In our study, 66.6% of patients presented with grade 2 pterygia. Similar

findings were seen in a study by Sushobhan Dasgupta et al ⁽¹⁰⁾ Late presentation may be due to lack of awareness and negligence to cosmesis as the patients belonged to rural areas.

It is a known fact that pterygia cause flattening of the cornea in the horizontal

meridian and presents with, "with the rule" astigmatism. We too found, preoperative "with the rule" astigmatism (WTR) in 73.33% cases (55 patients) similar to R Avisar et $al^{(11)}$. Majority of the patients presented with more than 2 dioptres of astigmatism.

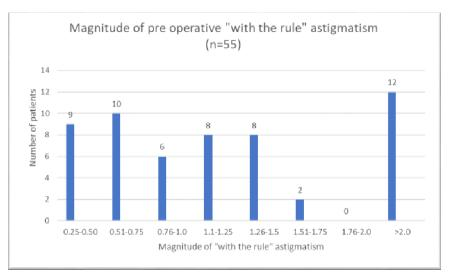

Figure 1:magnitude of astigmatism in 55 patients presenting with preoperative "with the rule" astigmatism

48.05% (37 patients) underwent pterygium excision followed by graft fixation with no sutures, no glue while 49.35% (38 patients) underwent graft fixation with sutures

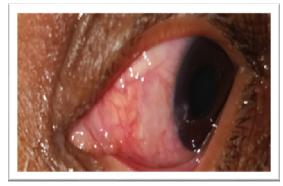

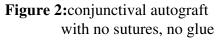

We found a trend of reduction in "with the rule" astigmatism in 45.45% cases due to a reduction in the pull of the lesion while 29.87% showed an increase in "with the rule" astigmatism which was due to healing of deep

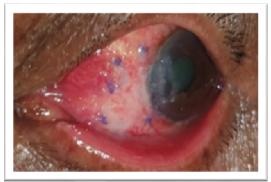

Fig 3: conjunctival autograft with sutures

keratectomy with extensive fibrosis. The most common postoperative complication was graft edema seen in 68.83% (53 patients). Surgically induced inflammation, delayed administration of steroids (to allow healing of the keratectomy) and variable tissue response to surgical trauma may be responsible for this. Similar results were found in a study by Kavita Salagar et $al^{(12)}$.

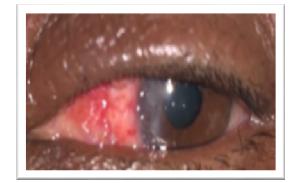

Figure 4:post-operative image showing graft edema

Other complications included graft hemorrhage in 10.38% (8 patients), graft retraction in 6.49% cases, corneal dellen in 2.59% cases, post-operative granuloma

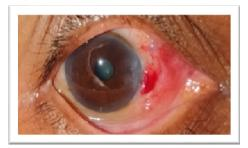

Figure 5: graft haemorrhage

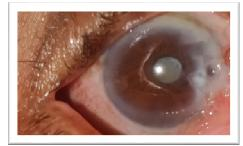

Figure 7: Corneal dellen

CONCLUSION

Nasal pterygium tends to affect middle-aged females, more commonly in rural areas and its late presentation even up to grade 2 pterygium is possible in rural areas.

Pterygium excision with conjunctival autograft provides good surgical outcomes

formation in 1 case, and recurrence in 2 cases (both of whom underwent graft fixation with sutures.

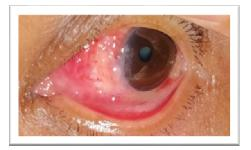

Figure 6: graft retraction

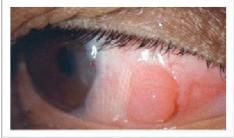

Figure 8: post-operative granuloma

with low recurrence and an overall reduction in preoperative astigmatism.

LIMITATIONS: Small sample size

short follow up period

CONFLICT OF INTEREST: NIL

The width of the pterygium on the cornea and its total area

REFERENCES:

- Sarkar P, Tripathy Pterygium. 1. K. [Updated 2021 Feb 14]. In: StatPearls Treasure Island [Internet]. (FL): **StatPearls** Publishing; 2021 Jan-. Available from: https://www.ncbi.nlm.nih.gov/books/NB K558907/
- Weinstein, O., Rosenthal, G., Zirkin, H., et al. Overexpression of p53 tumor suppressor gene in pterygia. Eye 16, 619–621 (2002). https://doi.org/10.1038/sj.eye.6700150
- 3. http://ocularcentre.com/wpcontent/uploads/2015/01/Surgical-Management-of-Pterygium.pdf
- Das S, Ramamurthy B, Sangwan VS. Deep lamellar keratoplasty for recurrent advanced pterygium. Ophthalmic Surg Lasers Imaging. 2009 Jan-Feb;40(1):43-5. doi: 10.3928/15428877-20090101-06. PMID: 19205495.
- Das AV, Podila S, Prashanthi GS, Basu
 S. Clinical profile of pterygium in patients seeking eye care in India: electronic medical records-driven big data analytics report III. Int Ophthalmol. 2020 Jun;40(6):1553-1563. doi: 10.1007/s10792-020-01326-3. Epub 2020 Feb 24. PMID: 32096104.
- Hashemi, Hassan et al. "The prevalence and determinants of pterygium in rural areas." Journal of current ophthalmology vol. 29,3 194-198. 11 Nov. 2016, doi:10.1016/j.joco.2016.09.002

- Nemesure B, Wu SY, Hennis A, Leske MC; Barbados Eye Studies Group. Nine-year incidence and risk factors for pterygium in the barbados eye studies. Ophthalmology. 2008 Dec;115(12):2153-8. doi: 10.1016/j.ophtha.2008.08.003. Epub 2008 Oct 18. PMID: 18930552.
- 8. DOI: http://dx.doi.org/10.18203/2320-6012.ijrms20171232
- Cajucom-Uy H, Tong L, Wong TY, Tay WT, Saw SM. The prevalence of and risk factors for pterygium in an urban Malay population: the Singapore Malay Eye Study (SiMES). Br J Ophthalmol. 2010 Aug;94(8):977-81. doi: 10.1136/bjo.2008.150847. Epub 2009 Dec 3. PMID: 19965830.
- Dasgupta, Sushobhan. (2016). Pterygium excision with suture-free, glue-free conjunctival autograft (SFGF-CAG): Experience of a tertiary care hospital of Northern India. Journal of Clinical Ophthalmology and Research. 4. 143-48. 10.4103/2320-3897.190788
- Avisar R, Loya N, Yassur Y, Weinberger D. Pterygium-induced corneal astigmatism. Isr Med Assoc J. 2000 Jan;2(1):14-5. PMID: 10892364.
- 12. Salagar, Kavita Mallikarjun, and Kalyanappa Gurlingappa Biradar. "Conjunctival autograft in primary and recurrent pterygium: a study." Journal of clinical and diagnostic research: JCDR vol. 7.12 (2013): 2825-7. doi:10.7860/JCDR/2013/7383.3767