

ISSN No. 2394-3971

Review Article

PORTAL VEIN THROMBOSIS: ETIOLOGY, DIAGNOSIS AND MANAGEMENT A REVIEW

*Waseem Raja Dar, Najeeb Ullah Sofi, Imtiyaz Ahmad Dar, Muzamil Latief, Manzoor Ahmad Wani, Prof. Jaswinder Singh Sodhi

Department of Internal Medicine, Division Gastroenterology Sheri Kashmir Institute of Medical Sciences, Soura J & K India 190011.

Submitted on: April 2015 Accepted on: April 2015 For Correspondence Email ID: drwaseem.mw@gmail.com

Abstract

Portal Vein Thrombosis (PVT) is a common clinical problem often found in Gastroenterology Clinics. It may occur with or without a pre-existing chronic liver disease. Clinical course may be acute or chronic. Clinical features vary in acute and chronic Portal Vein Thrombosis. Acute PVT usually presents with pain abdomen while as chronic PVT presents with features of Portal Hypertension. Management also differs—acute PVT is managed with anticoagulants while as chronic PVT is managed as portal hypertension.

Key Words: Portal Vein Thrombosis, Cirrhosis, Anticoagulants, Varices, Portal Hypertension

Introduction

Portal Vein Thrombosis is the commonest cause of portal hypertension in children; in adults it is one of the common causes of hypertension portal beside cirrhosis, particularly in developing countries. [1] In India, Portal Vein Thrombosis has been found responsible in about 50% cases of Portal Hypertension [2]. In a study of 517 children, Dilwari et al found that EHPVO was responsible for 54% cases of portal hypertension. [3]In another study of 75 children of variceal bleed, extrahepatic portal vein obstruction was found in 92% of them.

We here present a case series of three patients, each with a diagnosis of portal vein thrombosis due to different etiologies. A discussion of etiology, diagnosis and treatment follows.

Case No 1

A 40 year old male, nonalcoholic, craftsman by occupation presented to our OPD with complaints of progressive distension of abdomen two of months duration. Examination revealed an averagely built male with mild icterus; per abdomen spleen was palpable and ascites was present. Baseline investigations revealed bicytopenia (leukopenia and thrombocytopenia), hyperbilirubinemia and very high ALP (Table 1). Ascitic fluid analysis revealed no cells with SAAG of 1.79. Ultrasound of abdomen showed coarse liver with nodular surface with dilated Portal Vein (15mm) with echogenic thrombus in it with Doppler showing no flow through it. Spleen was 18cm. Endoscopy revealed severe portal hypertensive gastropathy with Grade II×I, III×I, I×I esophageal varices. Hepatitis B, C, D/Wilsons Profile/ANA/ were negative. A CT portovenogram was done that revealed dilated Portal Vein with ill-defined thrombus in it extending up to Superior Mesenteric Vein (Fig 1). Our full diagnosis was Chronic Liver Disease (CLD) with

Vein Portal Thrombosis. Endoscopic variceal ligation was done and other treatment (Aldactone, Lasix, Lactulose and Propranolol) also prescribed for CLD. Following eradication of varices. anticoagulation was started. Oral Vitamin K antagonists were given with overlap of low molecular heparin (LMWH). INR was maintained within a range of 2-3. Meanwhile patient is on waiting list for Liver Transplant. On follow up after 2 months of anticoagulation, his CT portovenogram shows minimal thrombus in Portal Vein with no obstruction to blood flow.

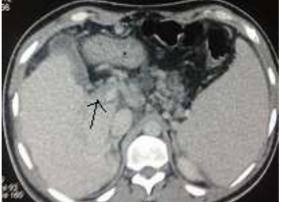

Fig 1. CT portovenogram showing dilated Portal Vein with thrombus in it (arrow)

Parameter	Case 1	Case 2	Case 3
Hb	11.5 g%	6.2 g%	10.6 g%
TLC	3100/mm ³	3400/mm ³	$1690/mm^{3}$
PLT	50,000/mm ³	274 lacs/mm^3	51,000/mm ³
MCV	88fL	70fL	83fL
MCH	25.9	20.9	24.9
Urea	28 mg/dl	16 mg/dl	25 mg/dl
Creatinine	1.3 mg/dl	0.8 mg/dl	0.6 mg/dl
Bilirubin	5.31 mg/dl	0.97mg/dl	0.67mg/dl
ALT	45 U/L	28 U/L	30 U/L
AST	39 U/L	39 U/L	39 U/L
ALP	1493 U/L	396 U/L	514 U/L
Total Protein	7.76 g/dl	5.76 g/dl	7.71 g/dl
Albumin	2.99 g/dl	2.3g/dl	3.38g/dl

Table 1: Baseline investigations of three patients.

Case No 2:

A 60 year old female was admitted in our Gastroenterology Department with complaints of right upper quadrant abdominal pain of 20 days duration. This pain had no relation with food and was not relieved by proton pump inhibitors or antispasmodics. On examination she was cachectic female with pallor; per abdomen there was mild epigastric tenderness with an ill-defined lump felt in epigastrium. Periumblical (Sister Mary) nodules were present. Baseline investigations revealed microcytic anemia (Table 1). Endoscopy showed an ulcero-infiltrative growth involving antrum and pylorus. Biopsy revealed moderately differentiated adenocarcinoma. USG abdomen revealed

dilated Portal Vein with echogenic thrombus inside, seen extending into right and left branches and into the Superior Mesenteric Vein. Contrast CT revealed circumferential thickening of Pylorus and associated hepatic attenuation transient density (THAD) of surrounding liver parenchyma. Portovenogram showed no enhancement of Portal vein with thrombus inside it extending into Superior Mesenteric Vein Our full diagnosis (Fig 2). was Adenocarcinoma stomach with portal vein thrombosis. Patient was started on anticoagulation – Oral Vitamin K antagonists with LMWH heparin overlap; INR kept between 2 to 3. Patient declined any palliative treatment for her malignancy.

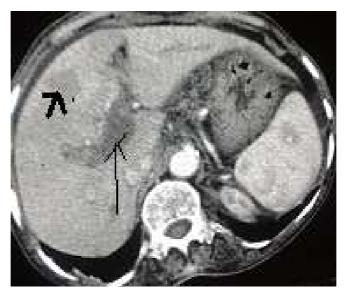

Fig 2. CT Portovenogram with Rt. Portal Vein showing Thrombus inside (arrow). THAD (Bold Arrow)

Case No 3

A 55 year old female presented to our Gastroenterology OPD with complaints of dyspepsia and dragging sensation in left hypochondrium for past 6 months. Patient had no history of jaundice, weight loss or bleeding from any orifice. On examination she was an averagely built female with mild pallor, per abdomen there was hepatosplenomegaly was present. Baseline investigations revealed bicytopenia (Table 1). Ultrasound abdomen showed dilated Portal Vein with thrombus inside with poor flow on Doppler. Endoscopy revealed high grade esophageal varices and gastric varices. CT Portovenogram showed partially occluding organized thrombus in main Portal Vein extending into right Portal Vein, Medico Research Chronicles, 2015

small periportal collaterals, splenic vein replaced by collaterals, splenomegaly and gastric varices (Fig 3).Liver Biopsy showed no features of cirrhosis. Bone Marrow examination revealed hypercellular marrow. JAK 2 Mutation was positive. Endoscopic variceal ligation (EVL) was done and patient planned for anticoagulation after eradication of varices. Unfortunately patient developed a massive GI bleed following Post EVL ulcer and succumbed.

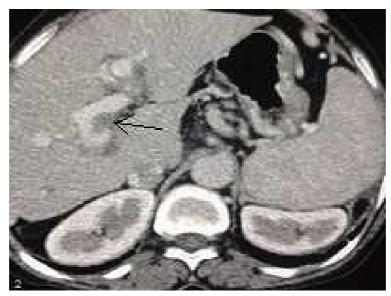

Fig. 3. Thrombus extending into Rt. Portal Vein. (Arrow)

Discussion:

Anatomy of Portal Vein:

Portal vein is formed in the retroperitoneum by confluence of Superior Mesenteric Vein and Splenic Vein behind the duodenal bulb. [4, 5]The portal bifurcation may be extrahepatic (48% of cases), intrahepatic (26%), or located right at the entrance of the liver (26%). Inside the liver, right portal vein divides into two sectoral branchesanterior and posterior; left portal vein has two parts-intrahepatic and extrahepatic parts. Sectoral branches divide into segmental branches; segmental veins then divide into subsegmental branches, which further divide into small veins leading to the portal venules of the liver acinus.

Definition

Portal vein thrombosis refers to the development of thrombosis within the extrahepatic portal venous system draining into the liver. Sometimes however the thrombosis may extend into Superior Mesenteric Vein or into the Splenic Vein. The thrombosis may also extend into the intrahepatic portal veins.

Etiology

Etiology of Portal Venous Thrombosis is quite varied. Both local as well as systemic factors have found to play a role in the generation of thrombus in the portal vein. All the three variables of Virchow's triad endothelial trauma, turbulent blood flow and hypercoagulability play role in portal vein thrombosis.

Downloaded from <u>www.medrech.com</u> "Portal vein thrombosis: Etiology, Diagnosis and Management—A Review"

Hypercoagulable States	Malignancies	
Myeloproliferative Disorders	HCC	
Antiphospholipid Syndrome	Gastric Malignancy	
Antithrombin deficiency	Cholangiocarcinoma	
Factor V Leiden Mutation	Bladder Cancer	
Nephrotic Syndrome		
Oral Contraception		
ProteinC, S deficiency		
PNH		
Sickle Cell disease		
Infections	Others	
Appendicitis	Inflammatory disease	
Cholangitis	Pancreatitis	
Diverticulitis	Choledochal Cyst	
Umblical vein infection	Umblical Vein Catheterisation	
Impaired Portal Vein Flow	Liver Transplantation	
I	TIPS	
Cirrhosis	Hepatic Vein Chemoembolization	
HCC		
Budd-Chiari Syndrome		

Table 2: Causes of Portal Vein Thrombosis

Thrombophilic disorders form an important cause of portal vein thrombosis, particularly in cases previously considered as idiopathic. Out of these, Myeloprolierative disorders are the most predominant; 20% portal vein thrombosis cases may have an underlying MPD. Frequently, they are the initial presentations of Myeloprolierative disorders. [6-10] The discovery of JAK2V617F mutation, found in approximately 90% of patients with polycythemia vera (PV), and in 50% of those with essential thrombocythemia primary (ET) or myelofibrosis (PMF), has modified the diagnostic approach to Myeloproliferative disorders which previously relied on bone biopsy (BMB) findings marrow and endogenous erythroid colony (EEC) formation assessment, both of which have limitations. In addition newer molecular

markers, particularly for JAK2-ive MPD patients have also emerged. [11-14] W515L and W515K mutations in the thrombopoietin receptor, MPL, deserve mention in this regard.

Portal vein thrombosis is an important complication of cirrhosis. The exact mechanism is unknown but several factors seem to be involved. Stagnant blood flow within the splanchnic circulation and imbalance in the procoagulant state in chronic liver disease has been proposed as possible mechanisms. PVT is encountered in 0.6 to 26% of individuals with liver cirrhosis. [15-17]The prevalence of PVT increases with the severity of liver disease, being 1% in individuals with compensated cirrhosis and up to 8-25% in candidates for liver transplantation.

Clinical Features

The clinical presentation of portal vein thrombosis can be acute or chronic. An acute episode may be asymptomatic or patient may present with abdominal pain, particularly if the thrombus extends to superior mesenteric veins and mesenteric venous arcade resulting in bowel infarction. Patients may then have severe abdominal pain, hematochezia and ascites. Commonest presentation however is a bout of hematemesis from ruptured esophageal hypertension.[18, varices due portal 19]Mortality from gastrointestinal bleeding secondary to variceal rupture amounts to approximately 2-5% in PVT patients. Patients usually have splenomegaly, but uncommon. Occasionally ascites is asymptomatic patients may be diagnosed on a routine abdominal scan. Children with portal vein hypertension may present with growth deficits. It has been assumed that chronic anemia due to intestinal venous congestion with secondary malabsorption may interfere with growth rate.

Patients with chronic portal vein thrombosis can have ectopic varices; commonest sites being bile duct, gallbladder, duodenum, and rectum. Patients may then present with obstructive jaundice, cholangitis and even choledocholithasis late in the natural course of the disease because of pseudosclerosing cholangitis or portal hypertensive biliopathy. **Diagnosis**

1. Ultrasound

Sonograms usually show an echogenic thrombus within the portal vein. However, recently formed thrombi may be anechoic or hypoechoic. Besides, intravascular red cell roleaux may appear as echogenic structures within patent vessels. Color Doppler shows attenuation of the flow signal normally obtained from the portal vein. Other findings include extensive collateral vessels in the portahepatis, an enlarged

occasionally spleen, and nonvisualization of the portal vein. [24]The diagnostic sensitivity and for Colour Doppler specificity Ultrasound (CDUS) in detecting portal vein thrombosis vary from 66% to 100%. [25]Contrast Enhaced Ultrasound seems to be the most sensitive and diagnosing specific test for vein thrombosis in malignant portal patients with cirrhosis.

2. CT Scan

CT scan shows a non-enhancing filling defect within the lumen. The thrombus is usually hypodense or isodense to surrounding soft tissues; a recent onset thrombus can however be hyperdense.

3. MRI

Diagnosis is based on identification of a defined low-signal structure within the main portal vein adjacent to a high signal gadolinium-containing lumen or inability to detect a main portal vein accompanied bv collateral vessels (cavernous transformation) or the detection of diminutive main portal vein. [27]Sensitivity and specificity of MRI for detecting main PVT were 100% and 98%, respectively.

Treatment

The treatment of acute and chronic portal vein thrombosis differs. In Acute PVT, main aim is to prevent or reverse portal vein thrombosis while in chronic PVT treatment is aimed at managing the complications of portal hypertension.

Acute PVT:

Thrombolytic therapy in acute PVT is reserved for patients with severe disease. Approaches include transhepatic and transjugular. [28]In a retrospective study of 20 patients, Hollingshead et al found that 15 patients exhibited some degree of lysis of the thrombus; 3 patients had complete resolution, 12 had partial resolution, and five had no resolution. Sixty percent of patients developed a major complication. i.e. bleeding. [29] De Santis et al that thrombolytic treatment of recent portal vein thrombosis with i.v. r-tPA and LMWH in patients with cirrhosis appears to be safe and effective and can significantly reduce pressure in esophageal varices.

Patients of acute PVT are treated with anticoagulants since spontaneous recanalisation is rare except in acute pancreatitis and umbilical vein sepsis. Anticaogulation is started within 30 days as rates of recanalisation decrease with time. [30, 31] When cirrhotic individuals with PVT are treated with anticoagulation. complete recanalization has been described in 33-45% while partial PV recanalization is observed in 15-35% of cases. The optimal anticoagulation regimen has not been determined vet. The choice of is particularly anticoagulation regimen difficult in cirrhotics. With regards to Vit K Antagonists, INR has only been validated in individuals with normal liver function on anticoagulation. LMWH stable dose depends on weight. Cirrhotics have large volume of distribution. so dose determination is difficult. Length of anticoagulation therapy for PVT in cirrhotic individuals is not known.

Thrombectomy in PVT can be done by 1) Surgical and 2) Mechanical methods. Surgical thrombectomy is not recommended. Mechanical thrombectomyis done by percutaneous transhepatic route. Drawbacks include intimal or vascular trauma to the portal vein that may promote recurrent thrombosis.

Chronic PVT

There is no role of primary prophylaxis in PVT associated portal hypertension. Management is to treat portal hypertension and its consequences. However there is a concern of extension of thrombosis with bblockers as well as vasopressors because of decrease in splanchnic blood flow. Endoscopic variceal ligation is safe and highly effective in children and adults with PVT. Shunt surgeries are indicated in 1) Failed endotherapy 2) Symptomatic Portal Biliopathy and 3) Symptomatic Hypersplenism. Distal splenorenal shunts have been shown to be effective in control of bleeding and long-term survival in patients with PVT.

First successful liver transplant in the presence of PVT was done in 1985. Liver transplant in portal vein thrombosis is associated with greater operative complexity, rethrombosis and reintervention, but has no influence on overall morbidity and mortality.

Conclusion

Portal Vein Thrombosis is a common clinical condition with varied etiology. Although chronic liver disease is the leading cause of PVT, other causes particularly Myeloprolierative disorders should be excluded. Besides malignancies deserve special mention because they change the prognosis of a patient with PVT. Acute PVT should be treated with anticoagulants to maintain an INR of 2 to 3, thrombolysis being reserved for selected few. Chronic PVT should be managed like any patient of portal hypertension. Prognosis largely depends on the underlying disease.

References

- 1. Anand C S, Tandon B N, Nandy S. The causes, management and outcome of upper gastrointestinal hemorrhage in an Indian hospital. Br J Surg 1983; 70:209-211.
- Dilawari J B, Chawla Y K. Extrahepatic portal venous obstruction. Gut. 1988; 29:554–5.
- Poddar U, Thapa BR, Rao KL, Singh K. Etiological spectrum of esphageal varices due to portal hypertension in Indian children: is it different from the West? J Gastroenterol Hepatol. 2008; 23: 1354–7.

- 4. Schultz S R, LaBerge J M, Gordon RL, et al. Anatomy of the portal vein bifurcation: intra- versus extrahepatic location: implications for transjugular intrahepatic portosystemic shunts. J VascIntervent. Radiol 1994; 5:457–459.
- 5. Yamane T, Mori K, Sakamoto K, Ikei S, Akagi Intrahepatic ramification of the portal vein in the right and caudate lobes of the liver. ActaAnat (Basel) 1988; 133:162–172.
- Baxter E J, Scott L M, Campbell P J, et al Acquired mutation of the tyrosine kinase JAK2 in human myeloproliferative disorders. Lancet 2005; 365: 1054-1061.
- James C, Ugo V, Le Couedic JP, et al A unique clonal JAK2 mutation leading to constitutive signalling causes polycythaemiavera. Nature 2005; 434: 1144-1148.
- Kralovics R, Passamonti F, Buser AS et al A gain-of-function mutation of JAK2 in myeloproliferative disorders. N Engl J Med 2005; 352: 1779-1790.
- 9. Levine RL, Wadleigh M, Cools J, et al Activating mutation in the tyrosine kinase JAK2 in polycythemia vera, essential thrombocythemia, and myeloid metaplasia with myelofibrosis. Cancer Cell 2005;7:387-397.
- 10. Patel RK, Lea NC, Heneghan MA, et al. Prevalence of the activating JAK2 tyrosine kinase mutation V617F in the Budd-Chiari syndrome.
- 11. Pardanani A D, Levine R L, Lasho T, et al. MPL515 mutations in myeloproliferative and other myeloid disorders: a study of 1182 patients.Blood 2006; 108: 3472-3476.
- 12. Pikman Y, Lee B H, Mercher T.et al MPLW515L is a novel somatic activating mutation in myelofibrosis with myeloid metaplasia. PLoS Med 2006; 3:e270.

- 13. Scott L M, Beer P A, Bench A J, Erber W N, Green A R Prevalence of JAK2 V617F and exon 12 mutations in polycythaemiavera. Br J Haematol2007;139:511-51
- 14. Scott L M, Tong W, Levine R L et al. JAK2 exon 12 mutations in polycythemia vera and idiopathic erythrocytosis. N Engl J Med2007; 356:459-468.
- 15. E. A. Tsochatzis, M. Senzolo, G. Germani, A. Gatt, and A.K. Burroughs, "Systematic review: portal vein thrombosis incirrhosis," Alimentary Pharmacology and Therapeutics, vol. 31,no. 3, pp. 366–374, 2010.
- A. Tripodi, Q. M. Anstee, K. K. Sogaard et al., "Hypercoagulability in cirrhosis: causes and consequences," Journal of Thrombosis and Haemostasis, vol. 9, no. 9, pp. 1715–1723, 2011.
- 17. Management of Anticoagulation for Portal Vein Thrombosis in Individuals with Cirrhosis: A Systematic Review. Genevi`eve Huard and Marc Bilodeau Hindawi Publishing Corporation International Journal of Hepatology Volume 2012.
- 18. Janssen H L A, Wijnhoud A, Haagsma E B, Uum S H M, Nieuwkerk C M J, Adang R P, et al. Extrahepatic portal vein thrombosis: aetiology and determinants of survival. Gut. 2001; 49: 720-4.
- 19. Gürakan F, Eren M, Kocak N, Yüce A, Özen H, Temizel IN, et al. Extrahepatic portal vein thrombosis in children: etiology and long-term follow-up. J ClinGastroenterol. 2004;38:368-72.
- 20. Mehrotra RN, Bhatia V, Dabadghao P, Yachha SK. Extrahepatic portal vein obstruction in children: anthropometry, growth hormone, and insulin-like growth factor 1. J PediatrGastroenterolNutr.
- 21. Bellomo-Brandão MA, Morcillo AM, Hessel G, Cardoso SR, Servidoni M de

F, da Costa-Pinto EA. Growth assessment in children with extrahepatic portal vein obstruction and portal hypertension. ArqGastroenterol. 2003;40:247-50

- 22. Khuroo MS, Yattoo GN, Zasyar SA, et al. Biliary abnormalities associated with extrahepatic portal venous obstruction. Hepatology 1993; 17: 807–13.
- 23. Dhiman RK, Puri D, Chawla Y, et al. Biliary changes in extrahepatic portal venous obstruction compression by collaterals or ischemia? GastrointestEndosc 1999; 50:646–52.
- 24. Tessler FN, Gehring BJ, Gomes AS, et al. Diagnosis of portal vein thrombosis: value of color Doppler imaging. AJR Am J Roentgenol 1991; 157: 293–6.
- 25. Diagnosis of benign and malignant portal vein thrombosis in cirrhotic patients with hepatocellular carcinoma: color Doppler US, contrastenhanced US, and fine-needle biopsy. Tarantino L. Francica G. Sordelli F, Giorgio I, Esposito A, Sorrentino P, de Stefano G, Di Sarno A, Ferraioli G, Sperlongano P. Abdom Imaging. 2006 Sep-Oct;31(5):537-44.
- 26. Portal vein thrombosis: CT features. Lee HK, Park SJ, Yi BH, Yeon EK, Kim JH, Hong HS. Abdom Imaging. 2008 Jan-Feb;33(1):72-9.
- 27. Accuracy of magnetic resonance imaging for preoperative detection

of portal vein thrombosis in liver transplant candidates. Shah TU, Semelka RC, Voultsinos V, Elias J Jr, Altun E, Pamuklar E, Firat Z, Gerber DA, Fair J, Russo MW.

- 28. Transcatheter Thrombolytic Therapy for Acute Mesenteric and Portal Vein Thrombosis. Michael Hollingshead, Charles T. Burke, Matthew A. Mauro, Susan M. Weeks, Robert G. Dixon, Paul F. Jaques. Journal of Vascular and Interventional Radiology Volume 16, Issue 5, Pages 651-661, May 2005.
- 29. Systemic thrombolysis of portal vein thrombosis in cirrhotic patients: a pilot study. De Santis A, Moscatelli R, Catalano C, Iannetti A, Gigliotti F, Cristofari F, Trapani S, Attili AF. Dig Liver Dis. 2010 Jun; 42(6):451-5. doi: 10.1016/j.dld.2009.08.009. Epub 2009 Oct 12.
- 30. M. G. Delgado, S. Seijo, and I. Yepes, "Efficacy and safety of anticoagulation onindividuals with cirrhosis and portal vein thrombosis," Clinical Gastroenterology and Hepatology.
- 31. C. Francoz, J. Belghiti, V. Vilgrain et al., "Splanchnic vein thrombosis in candidates for liver transplantation: usefulness of screening and anticoagulation," Gut, vol. 54, no. 5, pp. 691–697, 2005.

